

SPORTS MEDICINE ARTHROSCOPY REHABILITATION THERAPY TECHNOLOGY

Open Access

REVIEW

MACI - a new era?

Matthias Jacobi^{1,2*}, Vincent Villa¹, Robert A Magnussen¹ and Philippe Neyret¹

Abstract

Full thickness articular cartilage defects have limited regenerative potential and are a significant source of pain and loss of knee function. Numerous treatment options exist, each with their own advantages and drawbacks. The goal of this review is to provide an overview of the problem of cartilage injury, a brief description of current treatment options and outcomes, and a discussion of the current principles and technique of Matrix-induced Autologous Chondrocyte Implantation (MACI). While early results of MACI have been promising, there is currently insufficient comparative and long-term outcome data to demonstrate superiority of this technique over other methods for cartilage repair.

Introduction

Isolated chondral or osteochondral lesions of the knee are regularly found in a population undergoing knee arthroscopy [1,2]. Origins include traumatic injuries, abnormal joint loading, and osteochondritis dissecans among others. Cartilage lesions are often found in association with anterior cruciate ligament injuries, dislocations of the patella, limb malalignment, patellar maltracking and following significant meniscectomy [2-5]. Determining the ideal treatment of these lesions is problematic because it is often difficult to determine whether the patient's symptoms are caused by the cartilage lesion or by an associated pathology. It has been shown that even in isolation, these lesions may lead to significant pain and disability [6].

Damaged articular cartilage has limited or no healing capacity due its relative metabolic inactivity and lack of blood supply that permits only a limited response to injury [7,8]. These lesions may progress to generalized osteoarthritis over time [9]. Repairing isolated full-thickness cartilaginous defects has been therefore proposed to treat symptoms and prevent the development of osteoarthritis. Successful early treatment of these lesions would be of great benefit to patients as well as the health care system, as long-term morbidity and consequent high use of health service resources could be avoided [10]. Imaging studies facilitate the diagnosis of

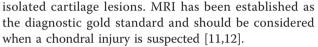

Many treatment options have been developed during the last decades to repair damaged articular cartilage [13]. The techniques can be grouped as bone marrow stimulation techniques such as drilling [14], abrasion [15], microfracture [16] and autologous matrix induced chondrogenesis (AMIC) [17]; direct chondral replacement techniques such as mosaicplasty [18], fresh osteochondral allograft transplantation [19], and periosteal transplantation [20]; and culture-based techniques such as Autologous Chondrocyte Implantation (ACI) [21] and Matrix-induced Autologous Chondrocyte Implantation (MACI) [22]. Each of these procedures can be performed in association with new techniques, materials, or growth factors, leading to the description of a huge number of treatment options that have been used in experimental and clinical settings [23].

This review will provide an overview on the historical development of cartilage repair. The main focus will be on the MACI technique and its variants and the clinical evidence for its use compared to other cartilage repair procedures.

Historical development of cartilage repair

As early as 1743 William Hunter stated that "ulcerated cartilage is a troublesome thing, once destroyed it is not repaired" [24]. In 1853 James Paget reported that there are "no instances in which a lost portion of cartilage has been restored, or a wounded portion repaired with new and well formed cartilage" [25].



© 2011 Jacobi et al; licensee BioMed Central Ltd. This is an Open Access article distributed under the terms of the Creative Commons Attribution License (http://creativecommons.org/licenses/by/2.0), which permits unrestricted use, distribution, and reproduction in any medium, provided the original work is properly cited.

^{*} Correspondence: ortho@mjacobi.ch

¹Hôpital de la Croix Rousse, Centre Albert Trillat, service orthopédie, pavillon R, Groupement Hospitalier Lyon Nord, 103, Grande Rue de la Croix Rousse, 69004 Lyon, France

Full list of author information is available at the end of the article

In 1941, Magnuson was among the first to describe operative treatment of diseased portions of articular surfaces. His concept of complete debridement of the knee joint for osteoarthritis was novel and original. He debrided the joint, including removal of osteophytes and a kind of abrasion was done [26]. Pridie took up the principle of Magnuson and described his own technique in 1951 [14]. On previously eburnated joint surfaces he performed drill holes via an open approach, perforating the subchondral lamina. He observed the growth of repair tissue and pain relief in his patients. This technique has shown to provide significant symptomatic improvement in 75% of patients at a mean of eight years following surgery [27]. Later, Johnson popularized arthroscopic abrasion arthroplasty, which was also based on Magnuson's

experiences [15]. The subchondral lamina was removed with an arthroscopic burr, releasing mesenchymal stem cells into the lesion and promoting the formation of repair tissue. Abrasion was often combined with lavage, debridement and partial meniscectomy. The technique was noted to relieve pain for up to 5 years, with better results noted in younger patients [28].

In the early 1990s, Steadman described the Microfracture technique [16,29]. He performed multiple perforations of the subchondral lamina with an arthroscopic awl. Possible advantages of this technique include avoidance of heat necrosis, which might be associated to the use of a drill burr, and preservation of enough subchondral bone to avoid any risk of collapse. Additionally, the development of angled awls allowed access to regions that were difficult to reach arthroscopically with a drill or burr. Encouraging results have noted at mediumterm follow-up, especially in younger patients; however, around 20% of patients are generally not satisfied after five years [30-32].

A final variant of bone marrow stimulation is the autologous matrix induced chondrogenesis (AMIC) technique published in 2005 by Behrens [17]. Following microfracture, a collagen scaffold is placed over the defect, holding the blood clot and mesenchymal stem cells released from the marrow in place over the defect, theoretically aiding the cartilage repair process [17]. Their group has reported good early results at a mean of three years post-operative [33].

Regardless of the specific technique, bone marrow stimulating procedures generally induce the formation of fibrocartilage as repair tissue [30,34]. This tissue has limited mechanical resistance compared with hyaline cartilage, potentially leading to earlier degradation and subsequent failure [35]. For this reason, alternative procedures have been developed in an attempt to create hyaline repair tissue.

Replacement of the injured cartilage is one such approach to restore the joint surface. Osteochondral

Autograft Transplantation (OAT) and mosaicplasty are techniques in which the injured cartilage is replaced with osteochondral plugs taken from non-weightbearing portion of the joint. Hangody initially described this technique in the 1990s and has demonstrated successful transplantation of autologous hyaline cartilage [18,29,36]. A single plug may be sufficient for small lesions, while larger lesions frequently require several grafts. Depending on lesion size and location, an open or arthroscopic approach may be undertaken. Alternatively, fresh osteochondral allografts can have been proposed for full-thickness osteochondral defects, particularly for defects greater than 3 cm in diameter or 1 cm in depth of the femoral condyles [19]. The success of mosaicplasty is limited in these large lesions due to donor site morbidity and healing seams at the recipient site. Results of mosaicplasty are often satisfactory in the medium term with slight deterioration over time [37,38].

Based on the work of Bentley and Greer, there has been increasing interest in the ability of transplanted chondrocytes to reform damaged articular cartilage [5]. Autologous chondrocyte implantation (ACI) was the first example of tissue engineering in cartilage repair. ACI was first utilized in humans in 1987 and first reported by Brittberg in 1994 [21]. In this technique, cultured chondrocytes are injected under a periosteal cover, which is sutured onto the defect. In order to contain the cultured chondrocytes in the defect, a watertight suture of the periosteum to the surrounding cartilage is required. A preliminary surgery is necessary to harvest autologous cartilage, followed by several weeks of cell culture. The technique changed over time to the second generation ACI, in which the periosteal membrane was replaced by a collagen scaffold [39]. ACI has been reported to yield good outcomes in a large percentage of patients as long as 10 to 20 years after implantation [40].

A later development was to culture the autologous chondrocytes on a three-dimensional artificial scaffold. This third generation chondrocyte transplantation technique, commonly referred to as the matrix-induced autologous chondrocyte implantation (MACI) technique, is detailed in the next section [22,41].

During the last two decades tremendous effort has been undertaken to shorten cell culture, engender other cells with chondrocyte-like characteristics, and to produce tissue easier for the surgeon to implant [31,42-44]. However few of these experimental developments have reached clinical application.

MACI procedure

Principle

The technical difficulty and need for a relatively large arthrotomy associated with the traditional ACI procedure

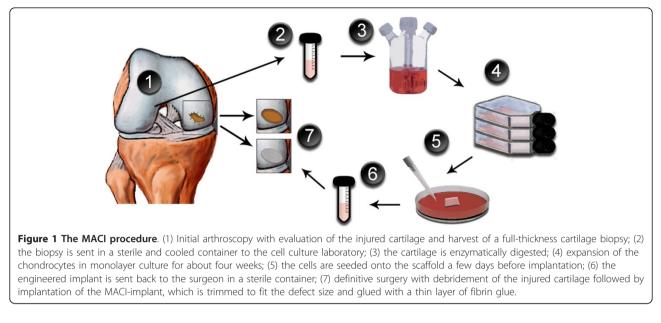

as well as a desire to improve the subsequent repair tissue have spurred the desire to develop an easier, more effective method of implanting cultured chondrocytes into the knee joint [41,45]. The principle is to culture autologous cells onto a three dimensional biocompatible scaffold, which is then implanted into the defect (Figure 1). As with the ACI technique, an initial arthroscopic harvest is necessary to obtain chondrocytes for culture. A full-thickness cartilage specimen is generally taken from a non-weightbearing region of the knee joint such as the area around the intercondylar notch or the lateral border of the trochlea. This initial surgery is also an opportunity to evaluate the lesion and to confirm the indication.

Graft preparation

The cartilage biopsy is enzymatically digested to release the chondrocytes entrapped in the collagen matrix. Expansion of chondrocytes is generally performed in monolayer culture to obtain fifteen to twenty million cells over about four weeks. A few days before implantation, the expanded chondrocytes are seeded onto a biodegradable scaffold [41]. A common problem in monolayer expansion of chondrocytes is the dedifferentiation of cells. Seeding of the cells onto a three dimensional collagen I/III scaffold can lead to at least partial redifferentiation. It has been shown that cells grown on the scaffold can synthesize typical chondrocyte matrix components including glycosaminoglycans, chondroitin sulfate and type II collagen. The S-100 protein, which is a cytoplasmic marker of chondrocytes, has also been detected [22,46,47].

Several different scaffolds are currently used in clinical settings. The matrix-induced ACI (MACI) method (Genzyme Biosurgery, Cambridge, Massachusetts, USA) relies on a purified and cell-free porcine collagen scaffold [41]. Hyalograft-C (Fidia Advanced Biopolymers, Abano Terme, Italy) utilizes a scaffold based on hyaluronic acid [48]. Novocart 3D (TETEC Tissue Engineering Technologies AG, Reutlingen, Germany) uses a collagen-chondroitin-sulfate based membrane. [49] Bio-Seed-C (Biotissue Technologies, Freiburg, Germany) relies on a fibrin and polymer-based scaffold of polyglycolic/polylactic acid and polydioxanone [50]. Cartipatch (Tissue Bank of France, Lyon, France) utilizes an agarose-alginate hydrogel scaffold [51]. Only the MACI technique is currently available in the United States. It has the largest clinical experience and the majority of published reports, including two randomized clinical trials, refer to this technique. For these reasons, our review will focus on the MACI technique.

Surgical technique

Implantation of the scaffold can be performed in an open or arthroscopic manner depending on the size and location of the lesion. The cartilage defect is first debrided down to the calcified cartilage layer without penetration of the subchondral lamina. The border of the lesion is then prepared to achieve stable and vertical edges. The cultured cartilage implant must then be trimmed to exactly match the defect size and not protrude beyond the margins. The implant is then fixed into the defect with a minimal amount of fibrin glue. The cell-seeded side is placed facing the subchondral bone. Pressure is applied for several minutes to ensure fixation. In uncontained and large defects the use of biodegradable bone anchors or limited suture fixation may be necessary to avoid graft delamination [41]. Surgical time is typically shorter than traditional ACI as implantation and fixation

are facilitated. Therefore it may be easier to perform concurrently with other interventions such as ligamentous reconstruction, bone grafting or high tibial osteotomy [52].

Rehabilitation

The goal of rehabilitation is to safely restore knee function including range of motion, muscle strength, and coordination while protecting the implanted graft during its maturation. After a short initial immobilization period, continuous passive motion (CPM) is recommended as it has been shown to stimulate synthesis of glycosaminoglycans, chondroitin sulfate and type II collagen [53]. Typically, eight to twelve weeks of limited weight bearing and progressive range of motion are advocated, followed by progressive advancement of activity level. A randomized controlled trial comparing standard (eleven weeks) versus accelerated (eight weeks) rehabilitation found no negative influence of accelerated rehabilitation at three months [54]; however, mid- and long-term results are not available. Full return to sports activities is generally not permitted until 18 months after surgery.

Results and State of the Evidence

MACI Procedure

MACI has been reported to be a successful method to treat symptomatic isolated cartilage defects. Many case series (level 4 evidence) are available reporting improvement of pain and function after this procedure in shortand medium-term follow-up [22,39,48,49,55-60]. Relevant clinical studies are summarized in table 1. MRI evaluation generally demonstrates filling of the cartilage defect; however, some hypertrophy, incomplete filling,

Table 1 Clinical Results of MACI

and limited integration with surrounding normal cartilage has been noted at up to 60 months postoperatively [39]. No data is currently available demonstrating that this procedure prevents or delays the development of osteoarthritis. Unfortunately, the vast majority of clinical evidence regarding MACI is based on small case series using a variety of techniques on heterogenous patient populations, the results of which are evaluated with a plethora of incomparable outcome measures. These factors impair the ability to compare results between studies, which are often contradictory [61].

Postoperative complications and adverse events associated with the MACI procedure have been reported in clinical studies, including tissue hypertrophy, infections, the need for subsequent surgical procedures, and treatment failure [22,39,45,62,63]. Reported incidence rates of postoperative complications are generally low (0-6.3%) [39,45,63]. One of the more common problems is hypertrophy of the repair site, which can be arthroscopically debrided [45].

Comparative Studies

In spite of significant research, none of the techniques described above consistently demonstrate superior clinical outcomes compared to the others [61,64], with some authors noting improved results with ACI [65] or mosaic-plasty [66] compared with marrow stimulation techniques and other noting no difference [30,34,59]. One randomized controlled trial comparing mosaicplasty to ACI favored mosaicplasty [67] another favored ACI [68].

Four prospective comparative studies are currently available that compare MACI to another cartilage repair procedure. Basad et al [69], Kon et al [70], and Visna

Author	Patients	Follow-up (months)	Study design	Major Findings
Basad [69]	60	24	Level I RCT versus Microfracture	Significantly larger improvements in Lysholm, Tegner and ICRS scores were noted in the MACI group
Visna[71]	50	12	Level I RCT versus microfracture	Significantly larger improvements in Lysholm, Tegner and IKDC scores were noted in the MACI group
Kon[70]	80	60	Level II Prospective cohort versus microfracture	Significantly larger improvement in IKDC score was noted in the MACI group. Results deteriorated from 2 to 5 years in microfracture but not MACI group
Bartlett [45]	47	12	Level I RCT versus ACI	Significant improvements in Cincinnati score and VAS were noted in both group - no significant differences between the two groups
Wondrasch [60]	31	24	Level 1 RCT Standard versus accelerated rehabilitation	Significant improvements in IKDC, KOOS, Lysholm and Tegner scores were noted in both group - no significant differences between the two groups
Behrens [22]	34	34	Level IV Case series	Significant improvements in Meyer, Lysholm and ICRS scores
Ebert[64]	35	120	Level IV Case series	Significant improvements in KOOS, SF-36 and MRI composite scores
D'Anchise [48]	35	24	Level IV Case series	Significant improvements in VAS, IKDC, Lysholm and Tegner scores

et al [71] compared various types of MACI to marrow stimulation techniques. Basad et al and Visna et al found the MACI procedure to be superior to marrow stimulation techniques at short-term follow-up (1 to 2 years) [70,71]. Kon et al noted some deterioration of microfracture results between 2 and 5 years postoperative, while MACI results were unchanged [69], Bartlett et al compared MACI with traditional ACI and noted no significant differences between the two groups [45]. Importantly, there are currently no studies comparing patients treated with MACI to an untreated control group.

Conclusions

The MACI technique is a safe procedure for the treatment of symptomatic articular cartilage lesions. It is a two-step procedure relying on expensive cell culture techniques. Technically, it facilitates surgery and reduces operative time and the need for open surgery compared to traditional ACI. Symptomatic improvement has been shown at short- and medium-term follow-up. Available comparative studies suggest that MACI may be superior to marrow stimulation techniques, but long-term outcome data and comparisons against conservative management are lacking. No data are currently available demonstrating its capacity to prevent or delay the onset of osteoarthritis. The role of MACI in cartilage repair surgery remains a subject of intense investigation and has yet to be fully defined.

List of abbreviations

ACI: Autologous chondrocyte implantation; MACI: Matrix-induced Autologous Chondrocyte Implantation; AMIC: Autologous Matrix Induced Chondrogenesis

Author details

¹Hôpital de la Croix Rousse, Centre Albert Trillat, service orthopédie, pavillon R, Groupement Hospitalier Lyon Nord, 103, Grande Rue de la Croix Rousse, 69004 Lyon, France. ²Orthopädie am Rosenberg, Rorschacherstrasse 150, 9000 St. Gallen, Switzerland.

Authors' contributions

MJ & VV wrote the manuscript. MJ prepared the artwork. RAM & PN edited and proofread the manuscript. All authors have read and approved the final manuscript.

Competing interests

The authors declare that they have no competing interests.

Received: 15 February 2011 Accepted: 20 May 2011 Published: 20 May 2011

References

- Hjelle K, Solheim E, Strand T, Muri R, Brittberg M: Articular cartilage defects in 1,000 knee arthroscopies. Arthroscopy 2002, 18:730-734.
- Curl WW, Krome J, Gordon ES, Rushing J, Smith BP, Poehling GG: Cartilage injuries: a review of 31,516 knee arthroscopies. *Arthroscopy* 1997, 13:456-460.
- Noyes FR, Bassett RW, Grood ES, Butler DL: Arthroscopy in acute traumatic hemarthrosis of the knee. Incidence of anterior cruciate tears and other injuries. J Bone Joint Surg Am 1980, 62:687-695, 757.

- Jacobi M, Wahl P, Bouaicha S, Jakob RP, Gautier E: Association between mechanical axis of the leg and osteochondritis dissecans of the knee: radiographic study on 103 knees. Am J Sports Med 2010, 38:1425-1428.
- 5. Bentley G, Greer RB: Homotransplantation of isolated epiphyseal and articular cartilage chondrocytes into joint surfaces of rabbits. *Nature* 1971, **230**:385-388.
- Heir S, Nerhus TK, Rotterud JH, Loken S, Ekeland A, Engebretsen L, Aroen A: Focal cartilage defects in the knee impair quality of life as much as severe osteoarthritis: a comparison of knee injury and osteoarthritis outcome score in 4 patient categories scheduled for knee surgery. Am J Sports Med 2010, 38:231-237.
- Ebert H: [Experiences with a cartilage-bone marrow extract in the treatment of rheumatic joint diseases]. Z Alternsforsch 1971, 25:49-52.
- Welsch GH, Trattnig S, Tichy B, Mamisch TC, Wondrasch B, Marlovits S: Tibial cartilage hypertrophy due to matrix-associated autologous chondrocyte transplantation of the medial femoral condyle. A case report. J Bone Joint Surg Am 2009, 91:1996-2001.
- Buckwalter JA, Mankin HJ: Articular cartilage: degeneration and osteoarthritis, repair, regeneration, and transplantation. *Instr Course Lect* 1998, 47:487-504.
- Macmull S, Skinner JA, Bentley G, Carrington RW, Briggs TW: Treating articular cartilage injuries of the knee in young people. *BMJ* 2010, 340: c998.
- 11. Potter HG, Chongle R: Magnetic resonance imaging assessment of chondral lesions and repair. J Bone Joint Surg Am 2009, 91(Suppl 1):126-131.
- 12. Potter HG, Foo LF: Magnetic resonance imaging of articular cartilage: trauma, degeneration, and repair. *Am J Sports Med* 2006, **34**:661-677.
- Smith GD, Knutsen G, Richardson JB: A clinical review of cartilage repair techniques. J Bone Joint Surg Br 2005, 87:445-449.
- 14. Pridie K: **A method of resurfacing osteoarthritic knee joints**. *J Bone Joint Surg Br* 1959, **41**:618-619.
- 15. Johnson LL: Arthroscopic abrasion arthroplasty historical and pathologic perspective: present status. *Arthroscopy* 1986, 2:54-69.
- Steadman JR, Rodkey WG, Briggs KK, Rodrigo JJ: [The microfracture technic in the management of complete cartilage defects in the knee joint]. Orthopade 1999, 28:26-32.
- Hallal PC, Wells JC, Bertoldi AD, Gazalle FK, Silva MC, Domingues MR, Carret ML, Araujo CL, Gigante DP: A shift in the epidemiology of low body mass index in Brazilian adults. *Eur J Clin Nutr* 2005, 59:1002-1006.
- Hangody L, Karpati Z: [New possibilities in the management of severe circumscribed cartilage damage in the knee]. Magy Traumatol Ortop Kezseb Plasztikai Seb 1994, 37:237-243.
- Beaver RJ, Mahomed M, Backstein D, Davis A, Zukor DJ, Gross AE: Fresh osteochondral allografts for post-traumatic defects in the knee. A survivorship analysis. J Bone Joint Surg Br 1992, 74:105-110.
- 20. Niedermann B, Boe S, Lauritzen J, Rubak JM: Glued periosteal grafts in the knee. Acta Orthop Scand 1985, 56:457-460.
- Brittberg M, Lindahl A, Nilsson A, Ohlsson C, Isaksson O, Peterson L: Treatment of deep cartilage defects in the knee with autologous chondrocyte transplantation. N Engl J Med 1994, 331:889-895.
- Franceschi F, Longo UG, Ruzzini L, Marinozzi A, Maffulli N, Denaro V: Simultaneous arthroscopic implantation of autologous chondrocytes and high tibial osteotomy for tibial chondral defects in the varus knee. *Knee* 2008, 15:309-313.
- Zheng MH, King E, Kirilak Y, Huang L, Papadimitriou JM, Wood DJ, Xu J: Molecular characterisation of chondrocytes in autologous chondrocyte implantation. Int J Mol Med 2004, 13:623-628.
- Raimondi MT, Bonacina E, Candiani G, Lagana M, Rolando E, Talo G, Pezzoli D, D'Anchise R, Pietrabissa R, Moretti M: Comparative chondrogenesis of human cells in a 3D integrated experimentalcomputational mechanobiology model. *Biomech Model Mechanobiol* 2011, 10:259-268.
- 25. Paget J: Healing of injuries in various tissues. Lext Sug Pathol 1853, 1:262-274.
- 26. Magnuson PB: Joint debridement. Surgical treatment of degenerative arthritis. *Surg Gynecol Obstet* 1941, **73**:1-9.
- Trattnig S, Pinker K, Krestan C, Plank C, Millington S, Marlovits S: Matrixbased autologous chondrocyte implantation for cartilage repair with HyalograftC: two-year follow-up by magnetic resonance imaging. *Eur J Radiol* 2006, 57:9-15.

- Dobbelaer R, Pfleiderer M, Haase M, Griffiths E, Knezevic I, Merkle A, Hongzhang Y, Candrian U, Castillo MA, Wood D, et al: Guidelines on stability evaluation of vaccines. *Biologicals* 2009, 37:424-434, discussion 421-423.
- Munirah S, Samsudin OC, Chen HC, Salmah SH, Aminuddin BS, Ruszymah BH: Measurement of sulphated glycosaminoglycans production after autologous 'chondrocytes-fibrin' constructs implantation in sheep knee joint. *Med J Malaysia* 2008, 63(Suppl A):35-36.
- Knutsen G, Drogset JO, Engebretsen L, Grontvedt T, Isaksen V, Ludvigsen TC, Roberts S, Solheim E, Strand T, Johansen O: A randomized trial comparing autologous chondrocyte implantation with microfracture. Findings at five years. J Bone Joint Surg Am 2007, 89:2105-2112.
- Candrian C, Barbero A, Bonacina E, Francioli S, Hirschmann MT, Milz S, Valderrabano V, Heberer M, Martin I, Jakob M: A novel implantation technique for engineered osteo-chondral grafts. *Knee Surg Sports Traumatol Arthrosc* 2009, 17:1377-1383.
- Lassandro F, Romano S, Ragozzino A, Rossi G, Valente T, Ferrara I, Romano L, Grassi R: Role of helical CT in diagnosis of gallstone ileus and related conditions. AJR Am J Roentgenol 2005, 185:1159-1165.
- Simi M, Leardi S, Pietroletti R, Baschieri I, Catani M, Ronga G, Manili G, Capitano S: [Hyperthyroidism in the elderly]. Ann Ital Chir 2005, 76:19-22.
- Knutsen G, Engebretsen L, Ludvigsen TC, Drogset JO, Grontvedt T, Solheim E, Strand T, Roberts S, Isaksen V, Johansen O: Autologous chondrocyte implantation compared with microfracture in the knee. A randomized trial. J Bone Joint Surg Am 2004, 86-A:455-464.
- Henderson I, Lavigne P, Valenzuela H, Oakes B: Autologous chondrocyte implantation: superior biologic properties of hyaline cartilage repairs. *Clin Orthop Relat Res* 2007, 455:253-261.
- Hangody L, Kish G, Karpati Z, Szerb I, Udvarhelyi I: Arthroscopic autogenous osteochondral mosaicplasty for the treatment of femoral condylar articular defects. A preliminary report. Knee Surg Sports Traumatol Arthrosc 1997, 5:262-267.
- Leumann A, Wiewiorski M, Egelhof T, Rasch H, Magerkurth O, Candrian C, Schaefer DJ, Martin I, Jakob M, Valderrabano V: Radiographic evaluation of frontal talar edge configuration for osteochondral plug transplantation. *Clin Anat* 2009, 22:261-266.
- Reguzzoni M, Manelli A, Ronga M, Raspanti M, Grassi FA: Histology and ultrastructure of a tissue-engineered collagen meniscus before and after implantation. J Biomed Mater Res B Appl Biomater 2005, 74:808-816.
- Richardson JB, Caterson B, Evans EH, Ashton BA, Roberts S: Repair of human articular cartilage after implantation of autologous chondrocytes. *J Bone Joint Surg Br* 1999, 81:1064-1068.
- Coen G, Moscaritolo E, Catalano C, Lavini R, Nofroni I, Ronga G, Sardella D, Zaccaria A, Cianci R: Atherosclerotic renal artery stenosis: one year outcome of total and separate kidney function following stenting. *BMC Nephrol* 2004, 5:15.
- Bahuaud J, Maitrot RC, Bouvet R, Kerdiles N, Tovagliaro F, Synave J, Buisson P, Thierry JF, Versier A, Romanet JP, *et al*: [Implantation of autologous chondrocytes for cartilagenous lesions in young patients. A study of 24 cases]. *Chirurgie* 1998, **123**:568-571.
- van Osch GJ, Brittberg M, Dennis JE, Bastiaansen-Jenniskens YM, Erben RG, Konttinen YT, Luyten FP: Cartilage repair: past and future–lessons for regenerative medicine. J Cell Mol Med 2009, 13:792-810.
- Francioli SE, Candrian C, Martin K, Heberer M, Martin I, Barbero A: Effect of three-dimensional expansion and cell seeding density on the cartilageforming capacity of human articular chondrocytes in type II collagen sponges. J Biomed Mater Res A 2010, 95:924-931.
- Bobick BE, Chen FH, Le AM, Tuan RS: Regulation of the chondrogenic phenotype in culture. Birth Defects Res C Embryo Today 2009, 87:351-371.
- Bartlett W, Skinner JA, Gooding CR, Carrington RW, Flanagan AM, Briggs TW, Bentley G: Autologous chondrocyte implantation versus matrix-induced autologous chondrocyte implantation for osteochondral defects of the knee: a prospective, randomised study. J Bone Joint Surg Br 2005, 87:640-645.
- Barlic A, Drobnic M, Malicev E, Kregar-Velikonja N: Quantitative analysis of gene expression in human articular chondrocytes assigned for autologous implantation. J Orthop Res 2008, 26:847-853.
- Masri M, Lombardero G, Velasquillo C, Martinez V, Neri R, Villegas H, Ibarra C: Matrix-encapsulation cell-seeding technique to prevent cell detachment during arthroscopic implantation of matrix-induced autologous chondrocytes. *Arthroscopy* 2007, 23:877-883.

- D'Anchise R, Manta N, Prospero E, Bevilacqua C, Gigante A: Autologous implantation of chondrocytes on a solid collagen scaffold: clinical and histological outcomes after two years of follow-up. J Orthopaed Traumatol 2005, 6:36-43.
- Gigante J: Tonsillectomy and adenoidectomy. Pediatr Rev 2005, 26:199-202, quiz 203.
- Calabresi L, Pisciotta L, Costantin A, Frigerio I, Eberini I, Alessandrini P, Arca M, Bon GB, Boscutti G, Busnach G, et al: The molecular basis of lecithin:cholesterol acyltransferase deficiency syndromes: a comprehensive study of molecular and biochemical findings in 13 unrelated Italian families. Arterioscler Thromb Vasc Biol 2005, 25:1972-1978.
- Selmi TA, Verdonk P, Chambat P, Dubrana F, Potel JF, Barnouin L, Neyret P: Autologous chondrocyte implantation in a novel alginate-agarose hydrogel: outcome at two years. J Bone Joint Surg Br 2008, 90:597-604.
- Goldberg AJ, Lee DA, Bader DL, Bentley G: Autologous chondrocyte implantation. Culture in a TGF-beta-containing medium enhances the re-expression of a chondrocytic phenotype in passaged human chondrocytes in pellet culture. J Bone Joint Surg Br 2005, 87:128-134.
- 53. Pestka JM, Schmal H, Salzmann G, Hecky J, Sudkamp NP, Niemeyer P: In vitro cell quality of articular chondrocytes assigned for autologous implantation in dependence of specific patient characteristics. Arch Orthop Trauma Surg 2010.
- Dell'Accio F, Vanlauwe J, Bellemans J, Neys J, De Bari C, Luyten FP: Expanded phenotypically stable chondrocytes persist in the repair tissue and contribute to cartilage matrix formation and structural integration in a goat model of autologous chondrocyte implantation. J Orthop Res 2003, 21:123-131.
- 55. Amin AA, Bartlett W, Gooding CR, Sood M, Skinner JA, Carrington RW, Briggs TW, Bentley G: The use of autologous chondrocyte implantation following and combined with anterior cruciate ligament reconstruction. *Int Orthop* 2006, **30**:48-53.
- Bachmann G, Basad E, Lommel D, Steinmeyer J: [MRI in the follow-up of matrix-supported autologous chondrocyte transplantation (MACI) and microfracture]. *Radiologe* 2004, 44:773-782.
- Bartlett W, Gooding CR, Carrington RW, Skinner JA, Briggs TW, Bentley G: Autologous chondrocyte implantation at the knee using a bilayer collagen membrane with bone graft. A preliminary report. J Bone Joint Surg Br 2005, 87:330-332.
- Ronga M, Grassi FA, Manelli A, Bulgheroni P: Tissue engineering techniques for the treatment of a complex knee injury. *Arthroscopy* 2006, 22:e571-573, 576.
- 59. Ronga M, Grassi FA, Bulgheroni P: Arthroscopic autologous chondrocyte implantation for the treatment of a chondral defect in the tibial plateau of the knee. *Arthroscopy* 2004, **20**:79-84.
- 60. Wondrasch B, Zak L, Welsch GH, Marlovits S: Effect of accelerated weightbearing after matrix-associated autologous chondrocyte implantation on the femoral condyle on radiographic and clinical outcome after 2 years: a prospective, randomized controlled pilot study. *Am J Sports Med* 2009, **37(Suppl 1)**:885-965.
- 61. Benthien JP, Schwaninger M, Behrens P: We do not have evidence based methods for the treatment of cartilage defects in the knee. *Knee Surg Sports Traumatol Arthrosc* 2010.
- Cecchetto G, Alaggio R, Dall'Igna P, Bisogno G, Ferrari A, Gigante C, Casanova M, Sotti G, Zanetti I, Carli M: Localized unresectable non-rhabdo soft tissue sarcomas of the extremities in pediatric age: results from the Italian studies. *Cancer* 2005, 104:2006-2012.
- Marlovits S, Striessnig G, Kutscha-Lissberg F, Resinger C, Aldrian SM, Vecsei V, Trattnig S: Early postoperative adherence of matrix-induced autologous chondrocyte implantation for the treatment of full-thickness cartilage defects of the femoral condyle. *Knee Surg Sports Traumatol Arthrosc* 2005, 13:451-457.
- Ebert JR, Robertson WB, Woodhouse J, Fallon M, Zheng MH, Ackland T, Wood DJ: Clinical and magnetic resonance imaging-based outcomes to 5 years after matrix-induced autologous chondrocyte implantation to address articular cartilage defects in the knee. Am J Sports Med 2011, 39:753-763.
- 65. Saris DB, Vanlauwe J, Victor J, Almqvist KF, Verdonk R, Bellemans J, Luyten FP: Treatment of symptomatic cartilage defects of the knee: characterized chondrocyte implantation results in better clinical outcome at 36 months in a randomized trial compared to microfracture. *Am J Sports Med* 2009, 37(Suppl 1):10S-19S.

- Montella M, Crispo A, Wynn-Bellezza J, Izzo F, Grimaldi M, Ronga D: The rising health and economic burden of chronic hepatitis C. J Hepatol 2004, 41:353-354, author reply 354-355.
- Horas U, Pelinkovic D, Herr G, Aigner T, Schnettler R: Autologous chondrocyte implantation and osteochondral cylinder transplantation in cartilage repair of the knee joint. A prospective, comparative trial. J Bone Joint Surg Am 2003, 85-A:185-192.
- Bentley G, Biant LC, Carrington RW, Akmal M, Goldberg A, Williams AM, Skinner JA, Pringle J: A prospective, randomised comparison of autologous chondrocyte implantation versus mosaicplasty for osteochondral defects in the knee. J Bone Joint Surg Br 2003, 85:223-230.
- 69. Basad E, Ishaque B, Bachmann G, Sturz H, Steinmeyer J: Matrix-induced autologous chondrocyte implantation versus microfracture in the treatment of cartilage defects of the knee: a 2-year randomised study. *Knee Surg Sports Traumatol Arthrosc* 2010, **18**:519-527.
- Ronga L, Palladino P, Tizzano B, Marasco D, Benedetti E, Ragone R, Rossi F: Effect of salts on the structural behavior of hPrP alpha2-helix-derived analogues: the counterion perspective. J Pept Sci 2006, 12:790-795.
- Ronga M, Baldo F, Zappala G, Cherubino P: Recombinant human bone morphogenetic protein-7 for treatment of long bone non-union: an observational, retrospective, non-randomized study of 105 patients. *Injury* 2006, 37(Suppl 3):S51-56.

doi:10.1186/1758-2555-3-10

Cite this article as: Jacobi et al.: MACI - a new era? Sports Medicine, Arthroscopy, Rehabilitation, Therapy & Technology 2011 3:10.

Submit your next manuscript to BioMed Central and take full advantage of:

- Convenient online submission
- Thorough peer review
- No space constraints or color figure charges
- Immediate publication on acceptance
- Inclusion in PubMed, CAS, Scopus and Google Scholar
- Research which is freely available for redistribution

BioMed Central

Submit your manuscript at www.biomedcentral.com/submit